



Ortho & Rheum Open Access Copyright © All rights are reserved by Vassilios Psychoyios

Cubital Tunnel Syndrome Caused By Uric Acid Tophi: An Unusual Case



Dimitrios Skouteris, Georgios Andritsos, Nikolaos Tasios and Vassilios Psychoyios*

5th Orthopaedic Department, Asklepieion Voulas General Hospital, Greece

Submission: April 30, 2017; Published: May 24, 2017

*Corresponding author: Vassilios Psychoyios, 5th Orthopaedic Department, Hand Service, Asklepieion Hospital, Vasileos Paulou 1 Str. 16673, Voula, Athens, Greece, Tel: 00302132164072; 00306972016960; Email: vaspsy@gmail.com

Abstract

We present a rare case of ulnar nerve compression by deposits of uric acid crystals at the cubital tunnel. Diagnosis of ulnar neuritis was largely based on the symptoms, patterns of paresthesia, and also specific patterns of muscle weakness. Nerve compression by tophi was documented during surgery. The tophi were completely resected and the nerve fully decompressed. Surgical treatment was followed by prompt recovery from ulnar neuropathy and also clinical symptoms. At twenty two months follow-up there was no evidence of recurrence. In the clinical setting of gout, tophi might be recognized as another cause of cubital tunnel syndrome. Given the high index of suspicion, early diagnosis and careful excision is associated with a satisfactory outcome

Keywords: Ulnar nerve compression; Tophaceous gout; Cubital tunnel syndrome

Introduction

Ulnar nerve compression at the elbow is quite common and second in incidence only to carpal tunnel syndrome [1,2]. Compression can occur at the epicondylar groove and also at the cubital tunnel which is indeed the most common site of entrapment. Compression at this site can be caused by a wide variety of anatomic and physiologic factors [3-5]. Consequently the differential diagnosis of ulnar neuropathies at the elbow region should include all possible anatomical sites of compression, systemic and metabolic disorders, such as diabetes mellitus or hypothyroidism, and also lesions that cause additional proximal or distal nerve compression, such as ganglia and soft-tissue tumors [2]. Entrapment neuropathy associated with tophaceous gout is however a rare occurrence. We present an unusual case of tophi compressing the ulnar nerve in the cubital tunnel which was successfully managed with surgical excision.

Case Report

The sixty seven-year-old man recently presented to our department with symptoms and signs of right cubital tunnel syndrome including persistent numbness and tingling in the ring and small finger of approximately sixteen months duration. He also complained of hand weakness and clumsiness as well as vague medial elbow pain. There was no history of trauma, previous surgical procedure in the same upper limb or recent illness; however, he mentioned a 20-year medical history significant for gout. Allopurinol was recommended but he has not been completely compliant with his medication. In addition, he occasionally needed non-steroidal anti-inflammatory drugs to treat acute attacks. Regarding the course of the disease, the patient has experienced only some sporadic attacks of acute inflammatory arthritis of the metatarsal-phalangeal joint at the base of the big toe. He has had no other signs of gouty arthritis in any other joint or history of swelling of his right elbow. He was moderately obese and also suffered from hypertension.

On examination, atrophy of the lumbrical and interosseous muscles of the hand most evident in the dorsal thumb web space was revealed. Weakness of the intrinsic muscles was documented with a Wartenberg's sign, a Froment's sign, and also side-toside confrontational testing [6]. The scratch collapse test that has recently been described for the assessment of cubital tunnel syndrome was also taken into consideration [7]. The test was found to be positive since a temporary loss of shoulder external rotation resistance when the examiner scratches the skin over the area of nerve compression. A positive Tinel test was evident along the course of the nerve as well as a positive elbow flexion test. Ulnar neuropathy was classified according to the McGowan grading system as III [8]. Static two-point discrimination was eight mm in the small finger. There were no signs of arthritis, redness or swelling of the involved elbow and the elbow range of motion was almost full and painless except for flexion which produced radiating pain in the medial side of the elbow down to the hand.

Laboratory data for this patient including the serum uric acid level at the time of presentation were within normal values but marked variability in uric acid measurements has been documented in his medical records. At operation a tophus 10x10x12 mm arose at the bed of the cubital tunnel compressing the nerve. Complete cubital tunnel release with resection of the uric acid tofi and anterior subcutaneous transposition of the nerve was performed. No other soft tissue of structure looked inflamed (Figures 1-3). Ulnar nerve compression by tophus was documented by examination of tophaceous material with compensated polarized light microscopy that identified the characteristic monosodium urate crystals. Operation was followed by prompt relief of pain and sensory disturbances. At the latest follow-up, 22 months postoperative. Sensory deficit was improved almost too normal but his muscle strength was 3/5 according to the Medical Research Council Scale for Muscle Strength.

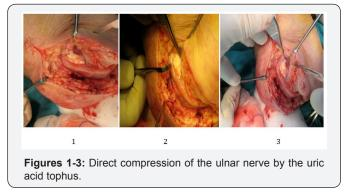

Discussion

Gout affects approximately 1-2% of the population in the developed countries, being the most common inflammatory arthritis in men. Indeed, epidemiological data show that in the past twenty years its prevalence has doubled [9]. Nonetheless, and despite its early recognition and the availability of effective therapy, the proper diagnosis and therefore treatment are still problematic [10]. Yet, in order to prevent complications accurate diagnosis and appropriate therapy are mandatory. Gout is characterized by chronic hyperuricemia and manifests as deposits of monosodium urate crystals known as tophi in the joints, tendons, and surrounding soft tissues. It may affect the musculoskeletal system at any site. However, it classically presents with recurrent and intense pain in the first metatarsophalangeal joint [11]. Other joints frequently involved in the early stage of gout include the midfoot, ankle, heel, and knee. The wrist, fingers, and elbows are more typical sites of attack later in the course of the disease. Extra-articular manifestations include tophi and renal stones [12]. Untreated or severe gout leads to visible and palpable tophaceous deposits and a destructive arthropathy. However, with the variety of medications available today for the treatment of acute attacks, the incidence of tophaceous gout is progressively diminishing.

Likewise, ulnar nerve compression at the elbow is quite common and second in incidence only to carpal tunnel syndrome [1,2]. Potentially, entrapment can occur at the arcade of Struthers, the medial intermuscular septum, the medial epicondyle, the cubital tunnel, and the deep flexor pronator aponeurosis. The most common site of entrapment is the cubital tunnel. Regional anatomical studies have revealed variability in the level of previous unidentified fibrous bands and suggest that proximal and distal ends of the cubital tunnel be explored [3,13]. Furthermore, a wide variety of lesions that cause nerve compression in the groove has been described in the literature. These lesions include tumors, ganglia, synovitis, osteochondromas, fracture fragments, arthritic spurs from the epicondyle or the olecranon [14-16].

Tophi are not a common cause of ulnar nerve compression and have not been highlighted in the literature. The present report identifies the case of a man with ulnar nerve compression caused by tophus. Cubital tunnel syndrome due to gouty tophi is a rare condition, and to our knowledge, only four such cases have previously been reported [17-19]. Nevertheless, in three of the aforementioned cases tophi were found at the epitrochlear groove and in only one case at the distal cubital tunnel arousing from the joint capsule. In the present case report the tophus was identified at the bed of cubital tunnel at the level of the joint capsule. On the other hand, however, tophi have been recognized as a potential cause of compressive neuropathies and specifically for carpal tunnel syndrome. In these references, mostly case reports, carpal tunnel syndrome is associated with flexor tendinitis in the carpal tunnel. Other structures where deposits of tophi can be found include carpal tunnel floor, transverse carpal ligament, flexor tendons, tendons sheath or even the median nerve [20-22].

In addition, quite a few cases are associated with bilateral involvement [21-24] and some fewer cases with acute compression [25]. Furthermore, there are references for patients who suffered an acute attack of gout in the wrist after surgical decompression of carpal tunnel syndrome [26-28]. The acute inflammatory reaction was resolved only when treated postoperatively with a combination of anti-inflammatory and anti-gout medication. The differential diagnosis of compressive neuropathies in the arms includes syndromes involving the nerve roots and brachial plexus, as well as the peripheral nerves. Often these conditions coexist. In the present case physical examination began at the neck and proceeded distally. There was no evidence of cervical disease. Electromyography and nerve conduction studies were not performed in this case. It is well known that electro diagnostic testing is a tool used as an adjunct to careful clinical evaluation in order to clarify both the nature and the location of the nerve dysfunction. Taken alone without clinical correlation, it does not establish a diagnosis neither can predict the surgical outcomes. Even in patients with clinical evidence of cubital tunnel syndrome, electromyography and nerve conduction velocities may have a false-negative rate in excess of 10%. Therefore, electro diagnostic studies should be reserved for when the clinical picture is not typical or obscured by other comorbidities [2,29,30].

In the present case the clinical presentation of ulnar nerve compression was indisputable and the diagnosis straightforward and thus no electro diagnostic testing were performed. Also, no radiographs of the elbow were taken in this case. Plain radiographs show typical changes only in advanced chronic gout when bony abnormalities have developed. In general bone abnormalities indicative of deposition of urate crystals are a late feature of gout typically found 15 years or more after the initial attack and are always present in patients with subcutaneous tophi. These abnormalities are most frequently asymmetric and confined to previously symptomatic joints [31].

In this case since there were no symptoms or clinical signs of elbow joint pathology and for that reason no radiographs were obtained. Furthermore, in a similar case of cubital tunnel syndrome caused by tophi [19], elbow radiographs did not reveal either degenerative changes or calcific deposition. Optimum treatment of ulnar nerve compression consists of early diagnosis and proper surgical treatment [2]. Various surgical techniques for decompression of the ulnar nerve have been described in the literature but a definitive gold standard does not exist. However, the chance for complete recovery is inversely related to the initial neuropathy grade but most patients exhibit an improvement of at least one McGowan grade. Therefore, treatment can be expected to be most successful in cases of mild neuropathy where it is estimated that more than 90% treated operatively achieve excellent results regardless of the procedure [32]. The advocated procedures include simple decompression, subcutaneous or sub muscular anterior transposition, medial epicondylectomy, and also partial medial epicondylectomy and yield reasonable long-term results even for patients with severe nerve lesions [33-36].

On the other hand there are some authors that do not recommend in situ decompression for severe cases of compressive neuropathy or favor anterior transposition of the nerve also in recurrent cases [2,37,38].

In the present case the simplest surgical option that would address the pathology was pursued. Furthermore, since there were no signs of the disease at the medial epicondyle no epicondylectomy was performed [1]. Twenty two months after the operation the patient remains symptom free. However, given that gout is a chronic disease a recurrence of tophi compression may be anticipated. Overall, cubital tunnel syndrome is common and can result in severe disability if diagnosis and treatment are delayed. A prompt diagnosis of nerve compression allows for earlier treatment that may result in a more favorable outcome. Complications are preventable with accurate diagnosis and appropriate therapy. In the differential diagnosis of cubital tunnel syndrome tophaceous compression over the ulnar nerve should be taken into consideration. A thorough history focused on determining associated risk factors is the keystone for the correct diagnosis. Once compression occurs the management should be surgical.

Conflict of Interest Statement

003

The authors of this article certify that they have NO affiliations with or involvement in any organization or entity with any financial or non-financial interest in the subject matter or materials discussed in the manuscript.

References

- 1. Palmer BA, Hughes TB (2010) Cubital tunnel syndrome. J Hand Surg Am Jan 35(1): 153-163.
- 2. Posner MA (1998) Compressive ulnar neuropathies at the elbow: I. Etiology and diagnosis. J Am Acad Orthop Surg 6(5): 282-288.
- 3. Karatsa A, Apaydin N, Uz A, Tubbs R, Loukas M, et al. (2009) Regional anatomic structures of the elbow that may potentially compress the ulnar nerve. J Shoulder Elbow Surg 18(4): 627-631.
- Ochiai N, Honmo J, Tsujino A, Nisiura Y (2000) Electro diagnosis in entrapment neuropathy by the arcade of Struthers. Clin Orthop Relat Res 378: 129-135.
- 5. O'Driscoll SW, Horii E, Carmichael SW, Morrey BF (1991) The cubital tunnel and ulnar neuropathy. J Bone Joint Surg Br 73(4): 613-617.
- 6. Buschbacher R (1997) Side-to-side confrontational strength-testing for weakness of the intrinsic muscles of the hand. J Bone Joint Surg Am 79(3): 401-405.
- Cheng CJ, Mackinnon-Patterson B, Beck JL, Mackinnon SE (2008) Scratch collapse test for evaluation of carpal and cubital tunnel syndromes. J Hand Surg 33(9): 1518-1524.
- 8. McGowan AJ (1950) The results of transposition of the ulna nerve for traumatic ulnar neuritis. J Bone Joint Surg 32(3): 293-301.
- 9. Richette P, Bardin T (2010) Gout. Lancet 375(9711): 318-328.
- 10. Rott KT, Agudelo CA (2003) Gout. JAMA. 289(21): 2857-2860.
- 11. Terkeltaub R (2010) Update on gout: new therapeutic strategies and options. Nat Rev Rheumatol 6(1): 30-38.
- 12. Agudelo CA, Wise CM (2001) Gout: diagnosis, pathogenesis, and clinical manifestations. Curr Opin Rheumatol 13(3): 234-239.
- 13. Spinner M, Kaplan EB (1976) The relationship of the ulnar nerve to the medial intermuscular septum in the arm and its clinical significance. Hand 8(3): 239-242.
- 14. Mitsionis G, Pakos EE, Gavriilidis I, Batistatou A (2006) Cubital tunnel syndrome due to giant cell tumour of tendon sheaths. Hand Surg 11(1-2): 89-91.
- 15. Kato H, Hirayama T, Minami A, Iwasaki N, Hirachi K (2002) Cubital tunnel syndrome associated with medial elbow Ganglia and osteoarthritis of the elbow. J Bone Joint Surg Am 84 (8): 1413-1419.
- Kim CH, Kim SH, Kim MS, Chang CH (2008) Cubital tunnel syndrome, associated with synovial chondromatosis. J Korean Neurosurg Soc 43(2): 109-110.
- 17. Akizuki S, Matsui T (1984) Entrapment neuropathy caused by tophaceous gout. J Hand Surg Br 9(3): 331-332.
- 18. Rinaldi E (1980) Rare causes of ulnar nerve compression in the epitrochlear groove. Ital J Orthop Traumatol 6(3): 401-405.
- 19. Nakamichi K, Tachibana S (1996) Cubital tunnel syndrome caused by tophaceous gout. J Hand Surg Br 21(4): 559-560.
- Janssen T, Rayan GM (1987) Gouty tenosynovitis and compression neuropathy of the median nerve. Clin Orthop Relat Res (216): 203-206.
- Pledger SR, Hirsch B, Freiberg RA (1976) Bilateral carpal tunnel syndrome secondary to gouty tenosynovitis: a case report. Clin Orthop 118: 188-189.

- 22. Chuang HL, Wong CW (1994) Carpal tunnel syndrome induced by tophaceous deposits on the median nerve: case report. Neurosurgery 34(5): 919-920.
- 23. Tsai CY, Yu CL, Tsai ST (1996) Bilateral carpal tunnel syndrome secondary to tophaceous compression of the median nerves. Scand J Rheumatol 25(2): 107-108.
- 24. Lianga J, Waslen GD, Penney CJ (1986) Tophaceous gout presenting with bilateral hand contractures and carpal tunnel syndrome. J Rheumatol 13: 230-231.
- Pai CH, Tseng CH (1993) Acute carpal tunnel syndrome caused by tophaceous gout. J Hand Surg Am 18(4): 667-699.
- Kalia K, Moossy J (1993) Carpal tunnel release complicated by acute gout. Neurosurgery 33(6): 1102-1103.
- 27. Graff SN, Seiler JG, Jupiter JB (1992) Acute gout after carpal tunnel release. J Hand Surg Am 17(6): 1031-1032.
- Calderon MS, Chung KC (1999) Case report. Initial manifestation of gout after carpal tunnel release. Br J Plast Surg 52(1): 76-77.
- 29. Tapadia M, Mozaffar T, Gupta R (2010) Compressive neuropathies of the upper extremity: update on pathophysiology, classification, and electro diagnostic findings. J Hand Surg Am 35(4): 668-677.
- 30. Greenwald D, Blum LC, Adams D, Mercantonio C, Moffit M, et al. (2006) Effective surgical treatment of cubital tunnel syndrome based on provocative clinical testing without electro-diagnostics. Plast Reconstr Surg 117(5): 87-91.



This work is licensed under Creative Commons Attribution 4.0 License **DOI:** 10.19080/0R0AJ.2017.07.555707

- Perezb Ruiz F, Dalbeth N, Urresola A, de Miguel E, Schlesinger N (2009) Imaging of gout: findings and utility. Arthritis Res Ther 11(3): 232.
- 32. Dellon AL (1989) Review of treatment results for ulnar nerve entrapment at the elbow. J Hand Surg Am 14(4): 688-700.
- 33. Gervasio O, Gambardella G, Zaccone C, Branca D (2005) Simple decompression versus anterior submuscular transposition of the ulnar nerve in severe cubital tunnel syndrome: a prospective randomized study. Neurosurgery 56(1): 108-117.
- 34. Nabhan A, Ahlhelm F, Kelm J, Reith W, Schwerdtfeger K, et al. (2005) Simple decompression or subcutaneous anterior transposition of the ulnar nerve for cubital tunnel syndrome. J Hand Surg 30(5): 521-524.
- 35. Goldberg BJ, Light TR, Blair SJ (1989) Ulnar neuropathy at the elbow: results of medial epicondylectomy. J Hand Surg Am. Mar 14(2): 182-188.
- 36. Efstathopoulos DG, Themistocleous GS, Papagelopoulos PJ, Chloros GD, Gerostathopoulos NE, et al. (2006) Outcome of partial medial epicondylectomy for cubital tunnel syndrome. Clin Orthop Relat Res 444:134-139.
- 37. Macadam SA, Gandhi R, Bezuhly M, Lefaivre KA (2008) Simple decompression versus anterior subcutaneous and submuscular transposition of the ulnar nerve for cubital tunnel syndrome: a metaanalysis. J Hand Surg Am 33(8): 1314.
- 38. Goldfarb CA, Sutter MM, Martens EJ, Manske PR (2009) Incidence of re-operation and subjective outcome following in situ decompression of the ulnar nerve at the cubital tunnel. J Hand Surg 34(3): 379-383.

Your next submission with Juniper Publishers will reach you the below assets

- Quality Editorial service
- Swift Peer Review
- Reprints availability
- E-prints Service
- Manuscript Podcast for convenient understanding
- · Global attainment for your research
- Manuscript accessibility in different formats (Pdf, E-pub, Full Text, Audio)
- Unceasing customer service

Track the below URL for one-step submission https://juniperpublishers.com/online-submission.php